## **Feminine IC**

The *Feminine IC* has a rounded profile with the medial aspect containing a ramus angle consistent with female pelvic anatomy and a well defined pocket to contain the ischium.



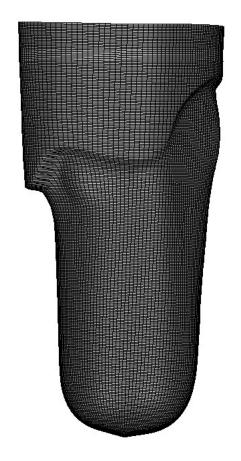

**Posterior** 

**View** 



Proximal View

OA40 Bock®
QUALITY FOR LIFE